



1 / 17

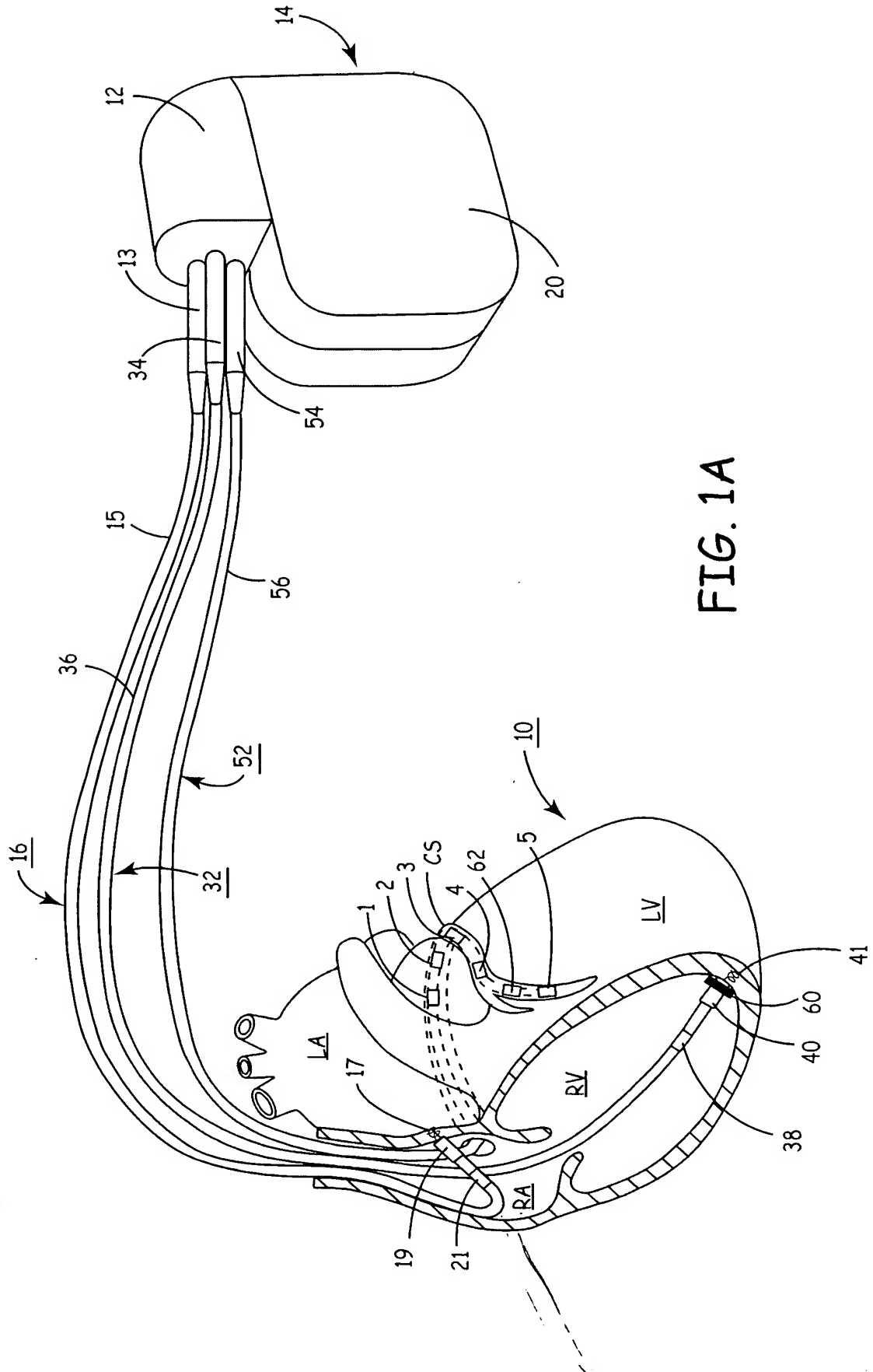

FIG. 1A

2/17

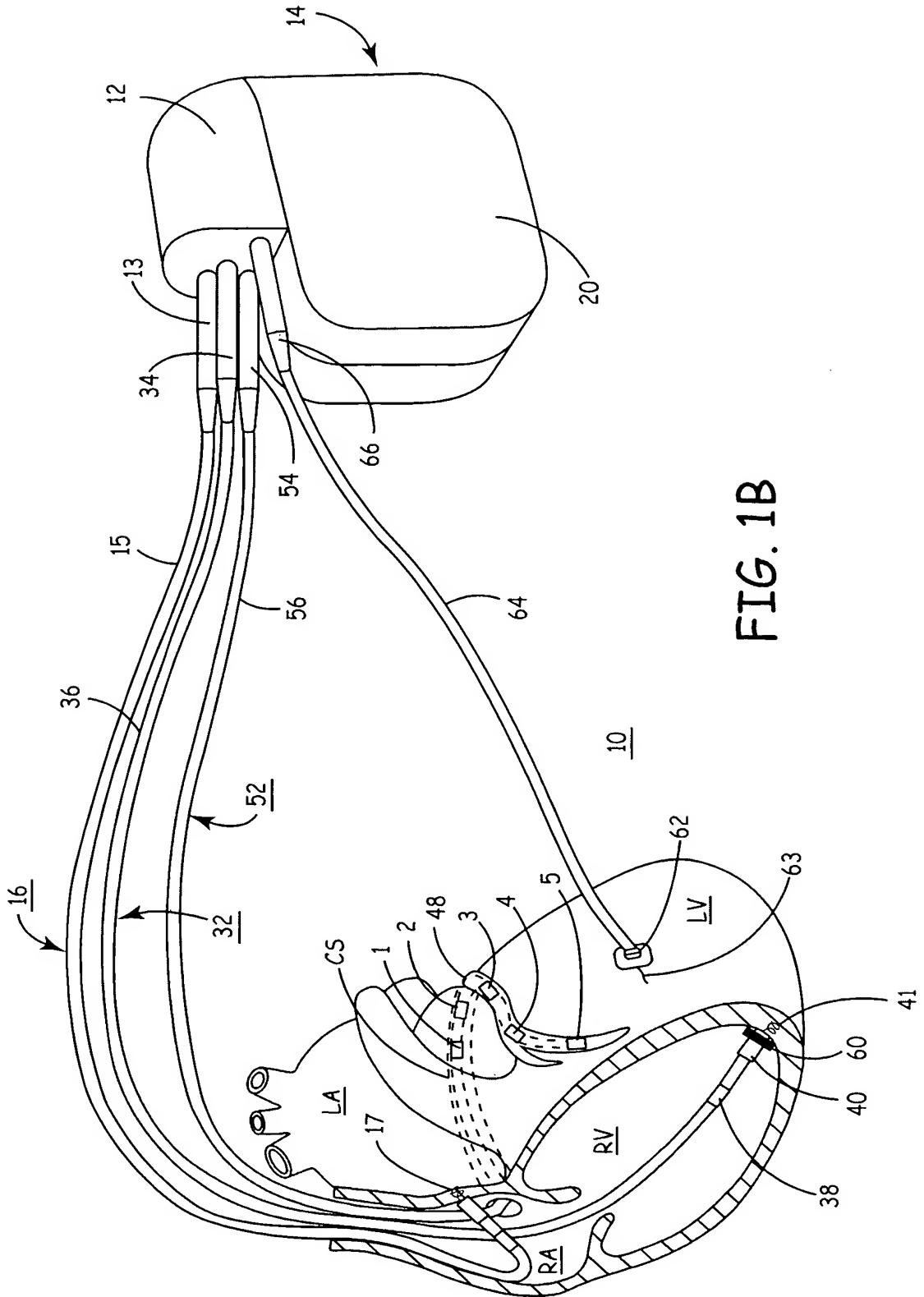

FIG. 1B



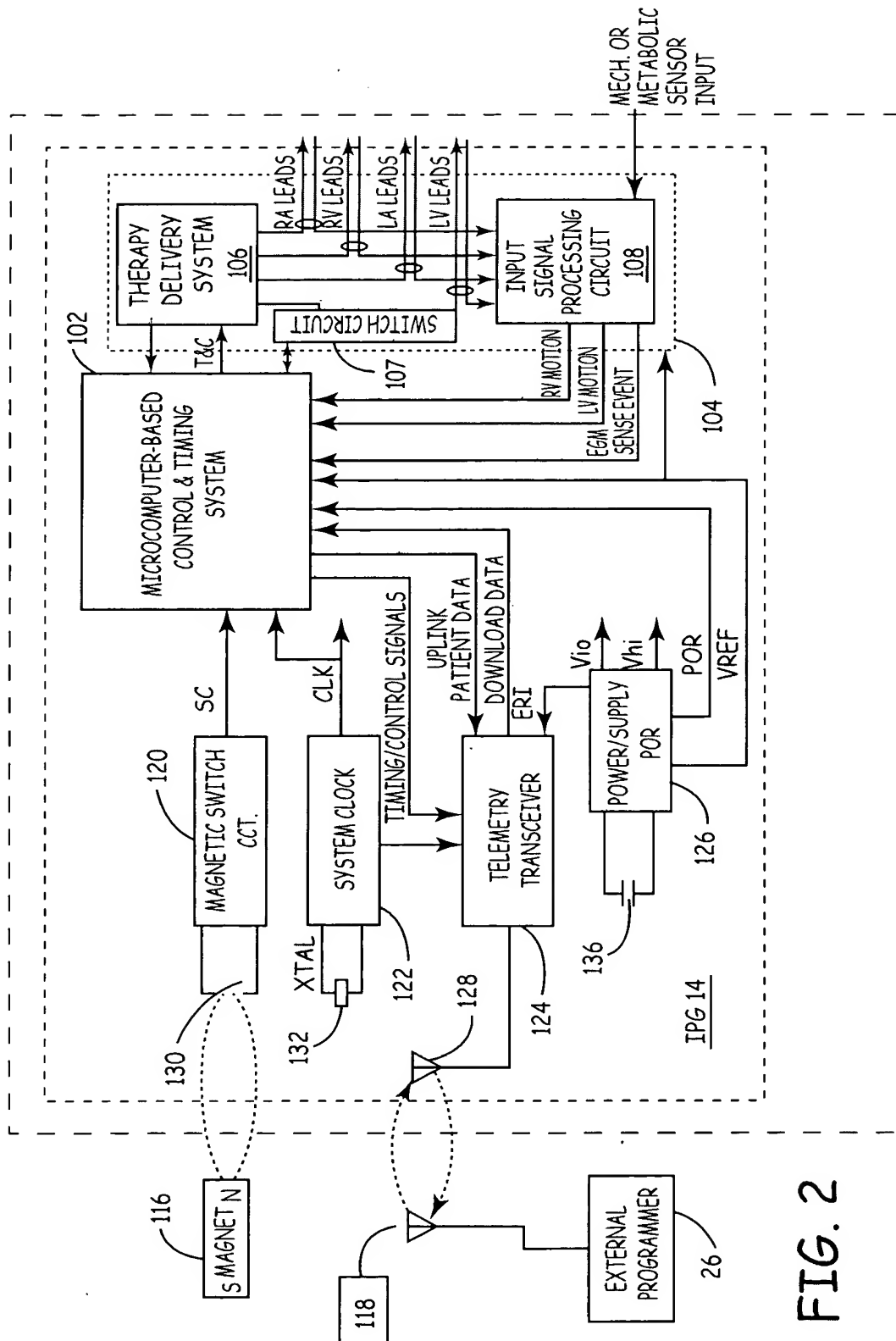

4/17



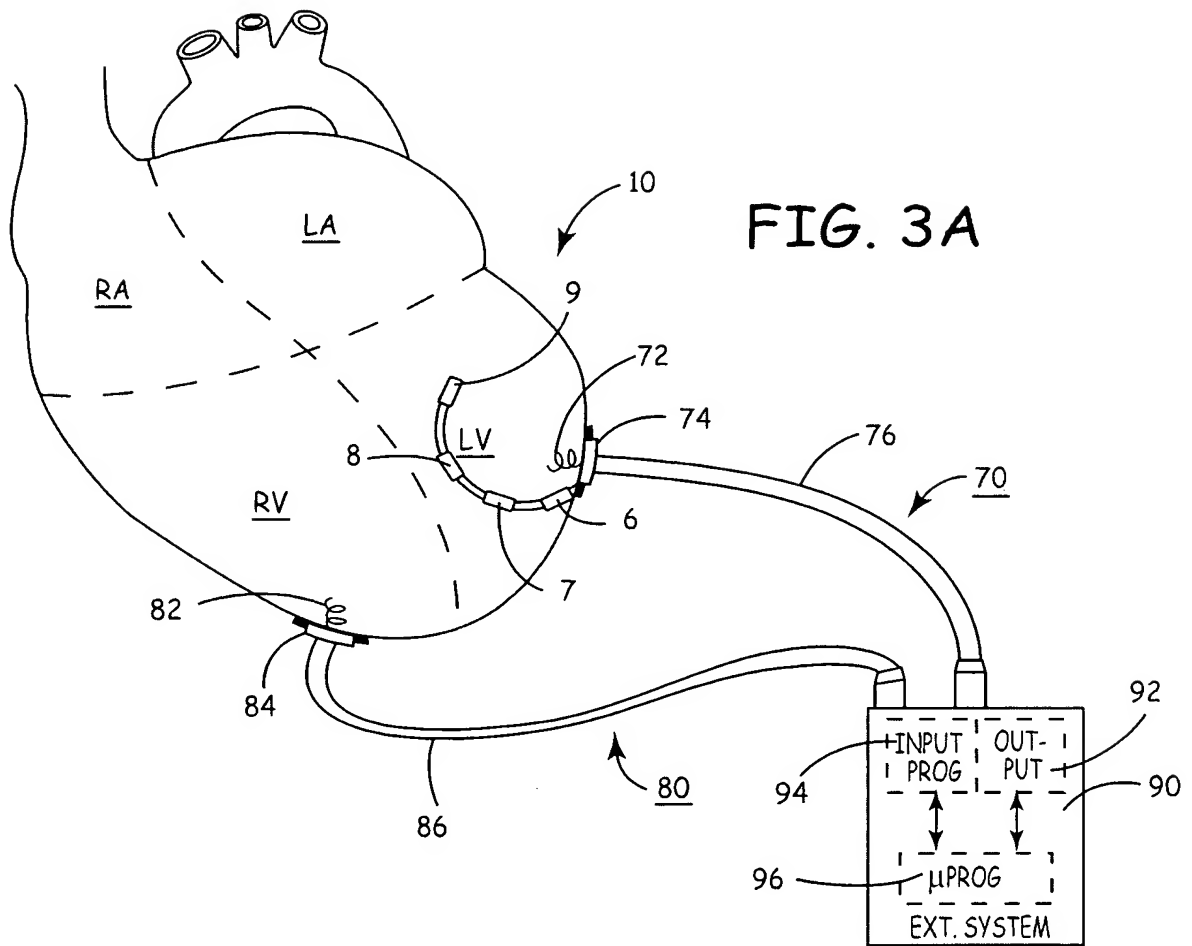

5/17

## CORONARY ARTERY TERRITORIES

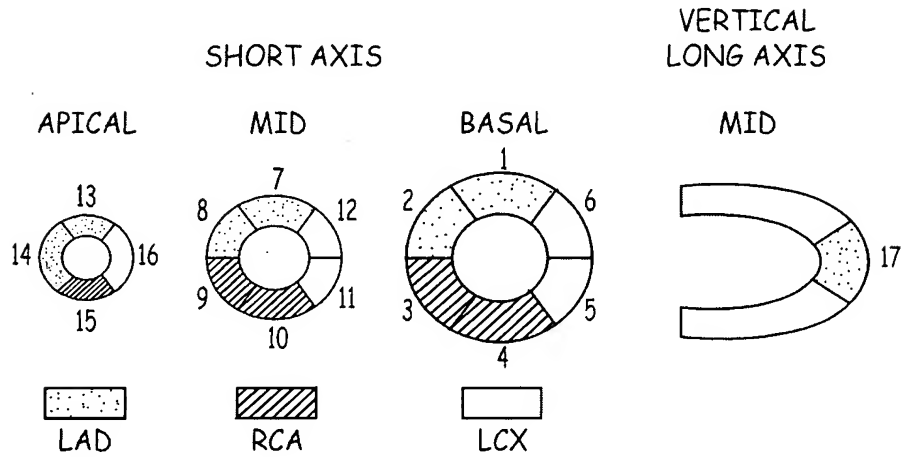

FIG. 3B

## LEFT VENTRICULAR SEGMENTATION



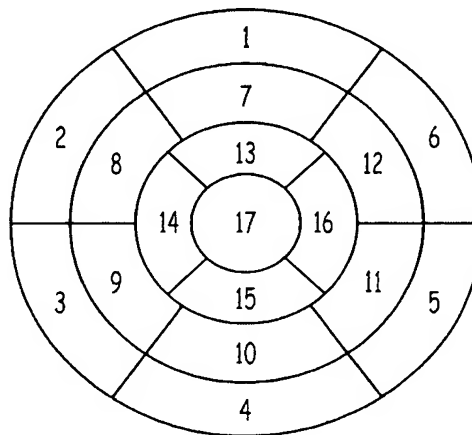

- |                        |                       |                     |
|------------------------|-----------------------|---------------------|
| 1. basal anterior      | 7. mid anterior       | 13. apical anterior |
| 2. basal anteroseptal  | 8. mid anteroseptal   | 14. apical septal   |
| 3. basal inferoseptal  | 9. mid inferoseptal   | 15. apical inferior |
| 4. basal inferior      | 10. mid inferior      | 16. apical lateral  |
| 5. basal inferolateral | 11. mid inferolateral | 17. apex            |
| 6. basal anterolateral | 12. mid anterolateral |                     |

6/17

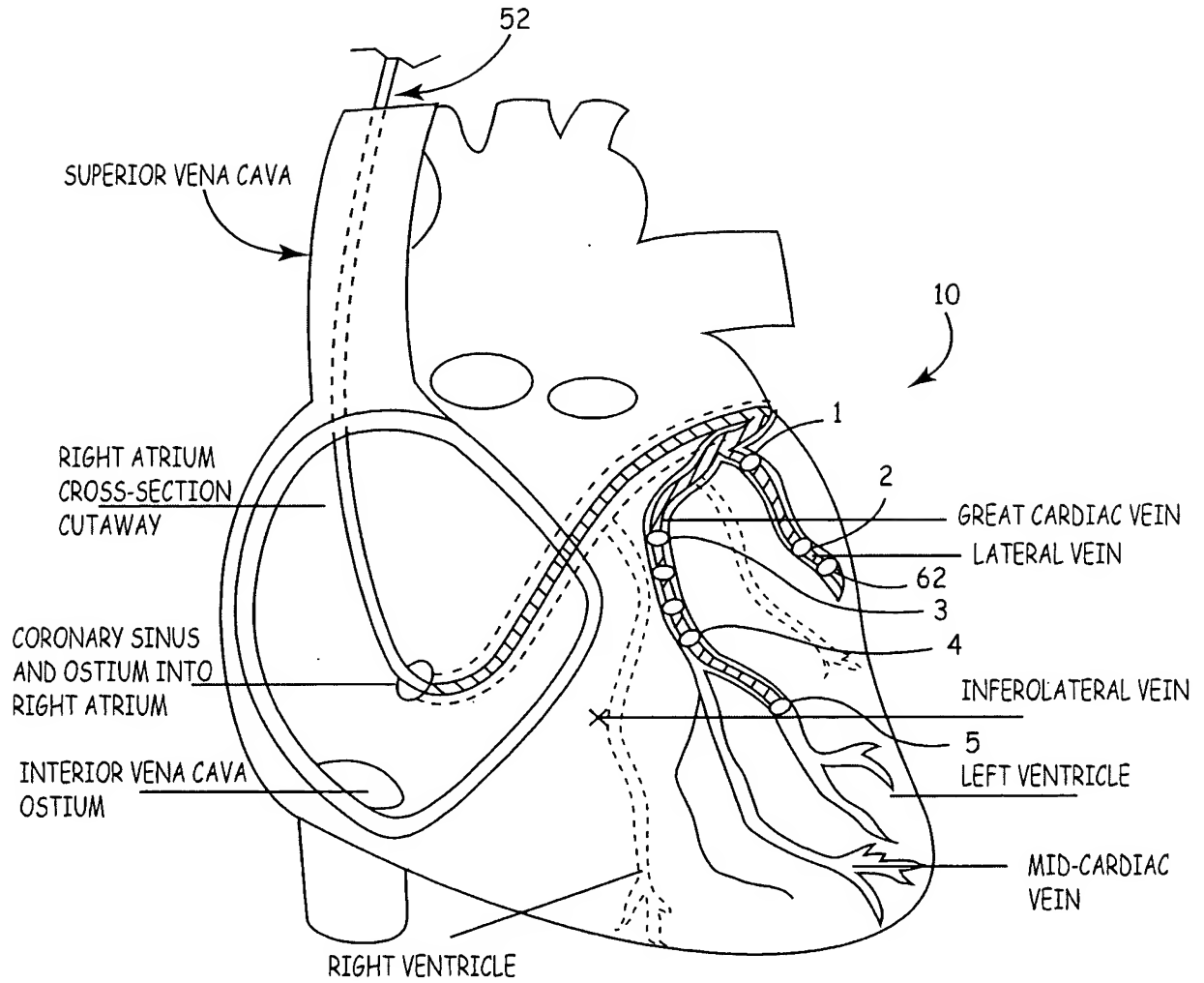

FIG. 3C

7/17

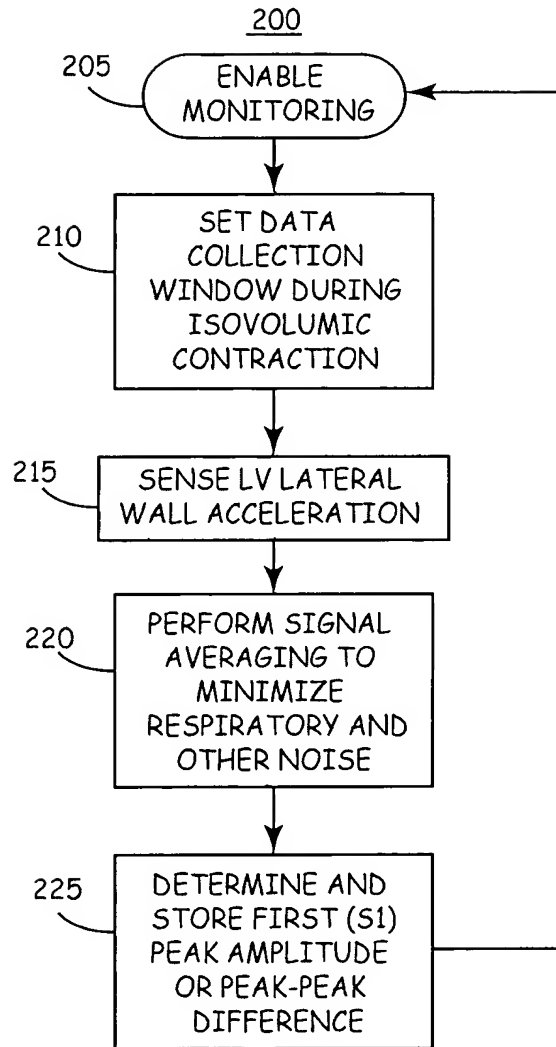

FIG. 4

8/17

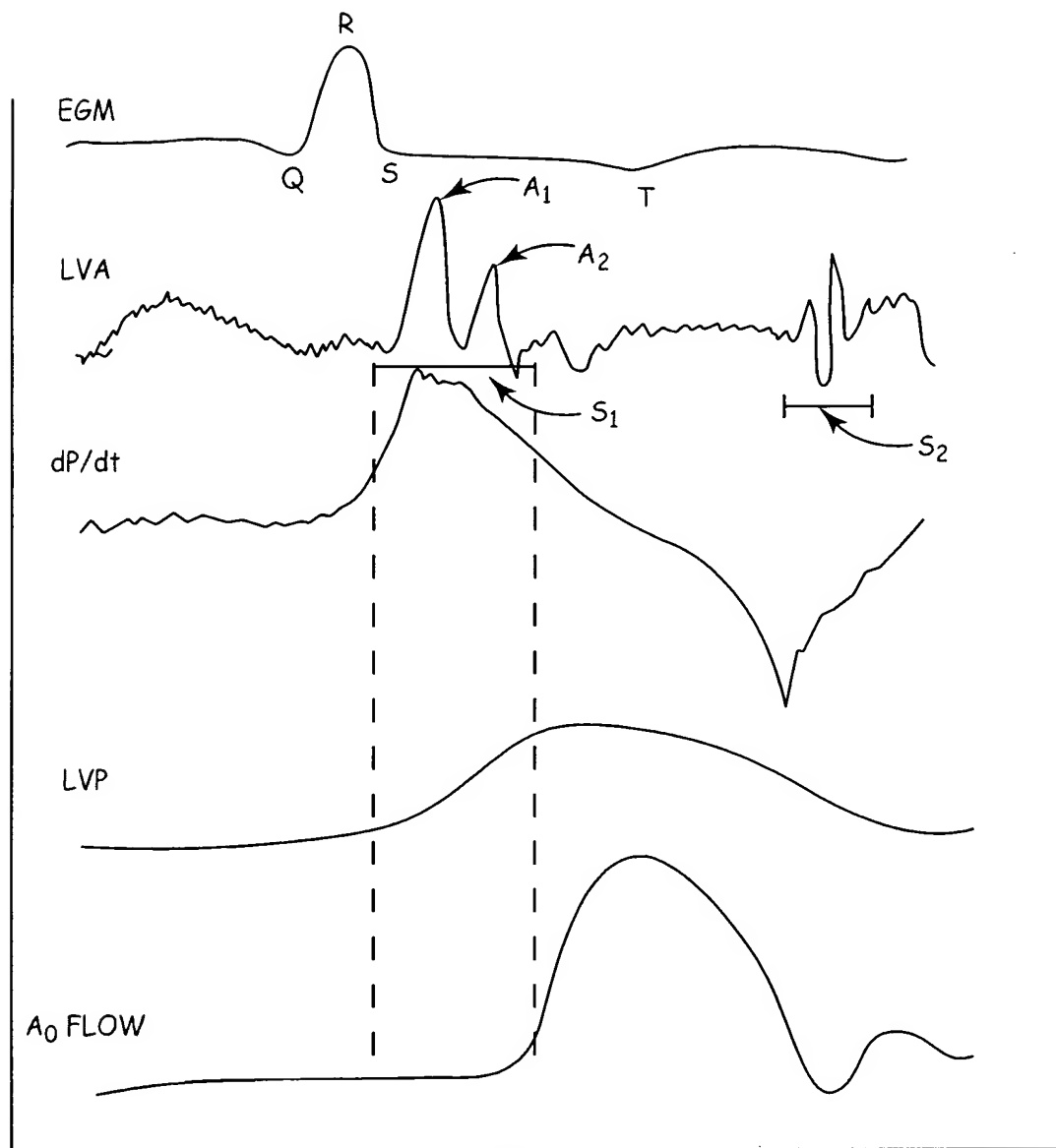

FIG. 5



9/17



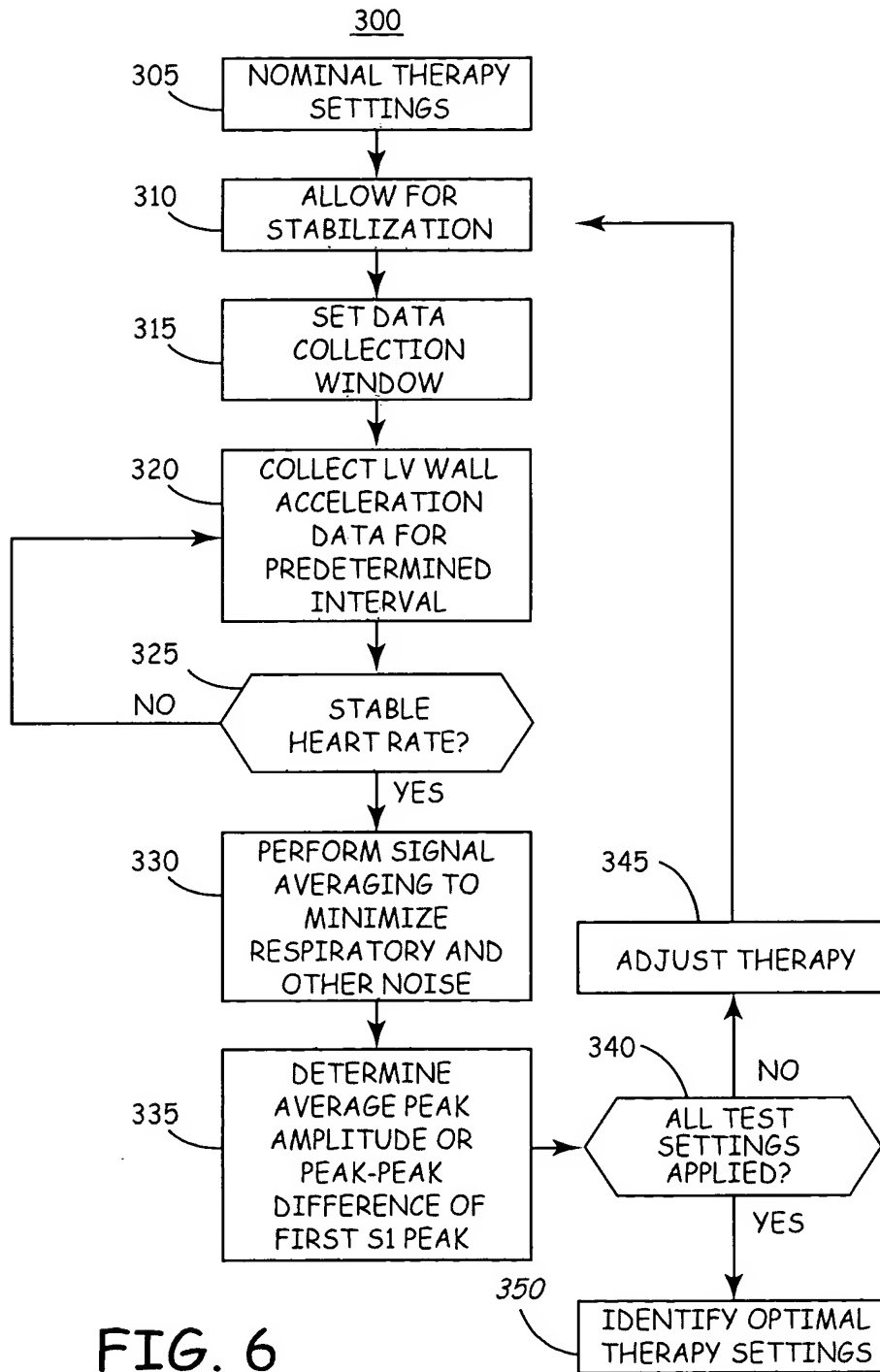

10/17

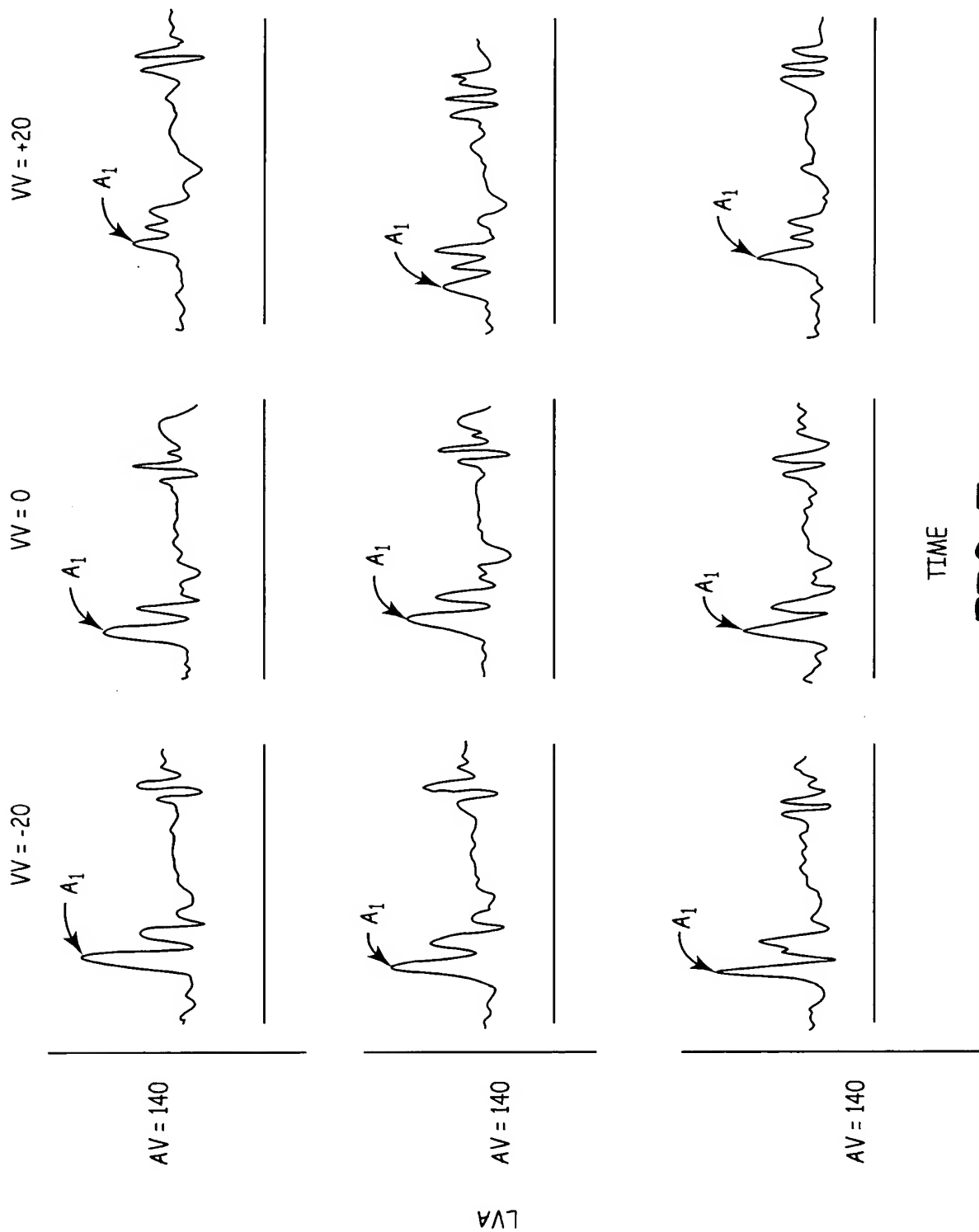

FIG. 7

11/17

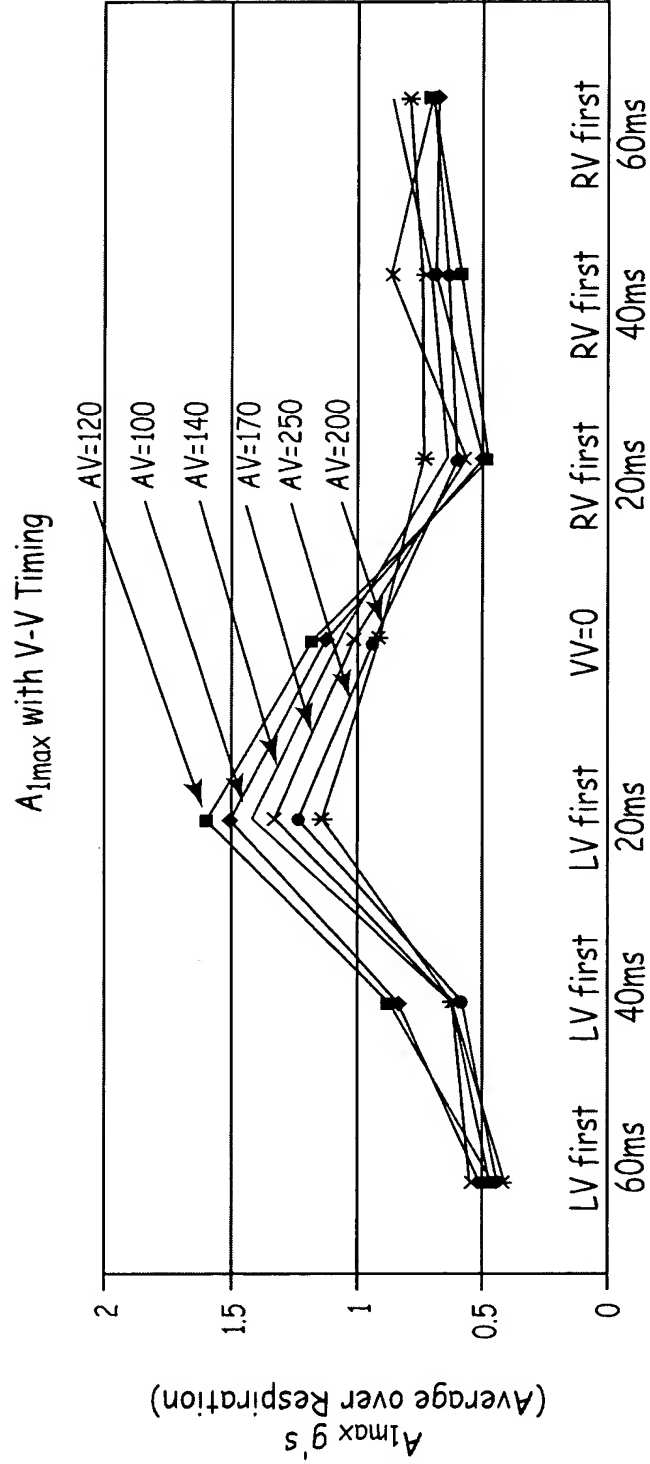

FIG. 8

12/17

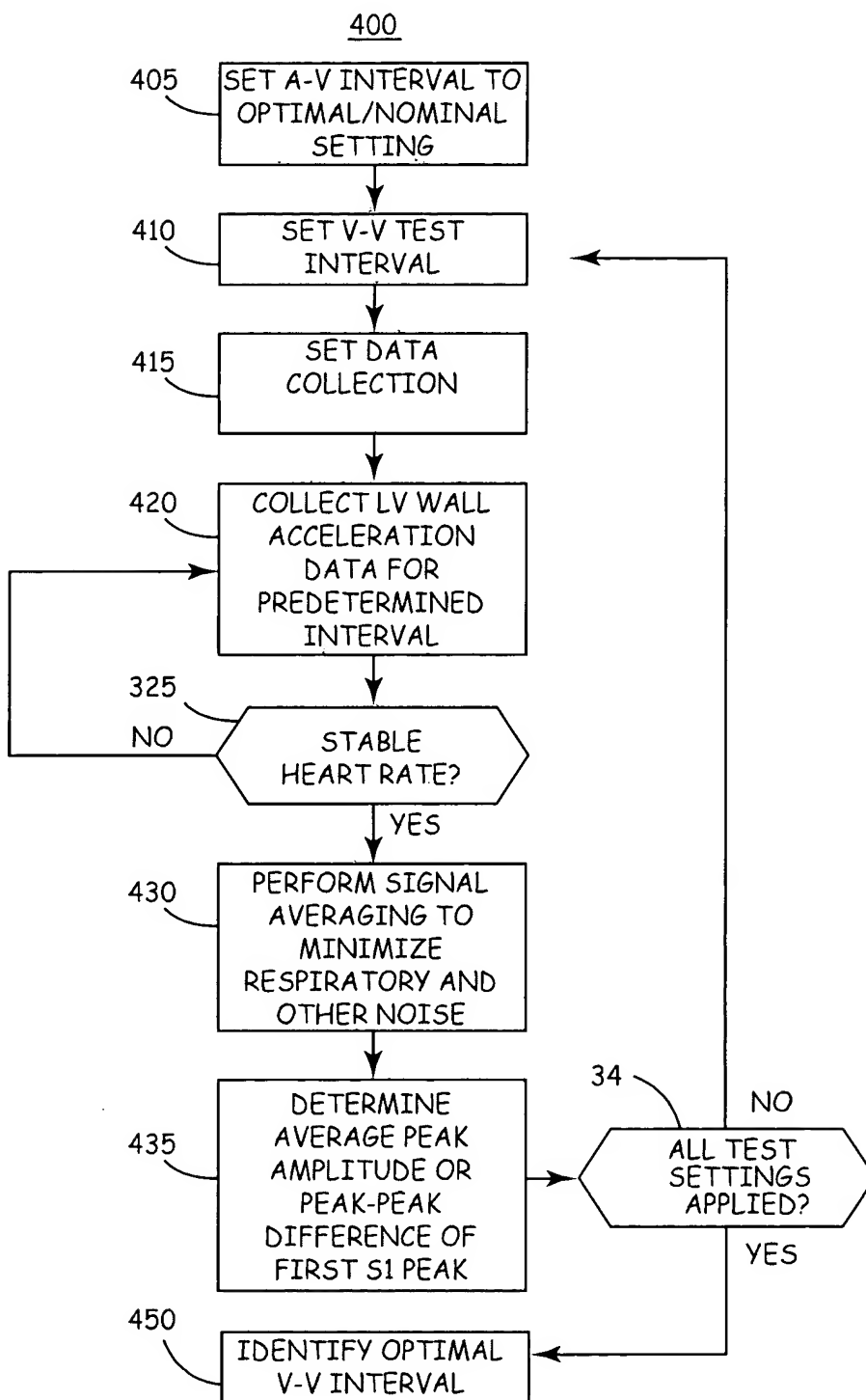

FIG. 9

13/17

500

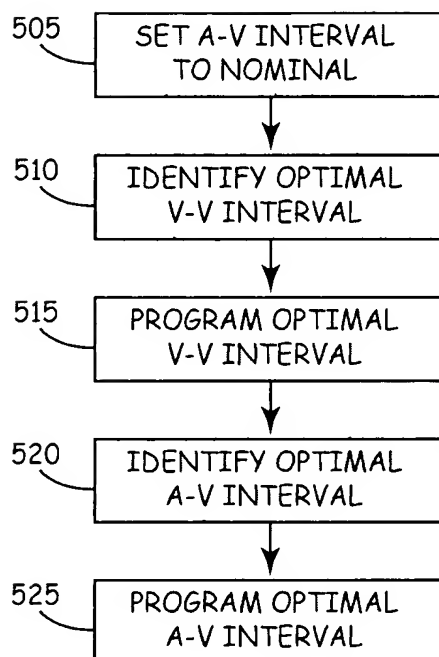

FIG. 10

14/17

FIG. 11

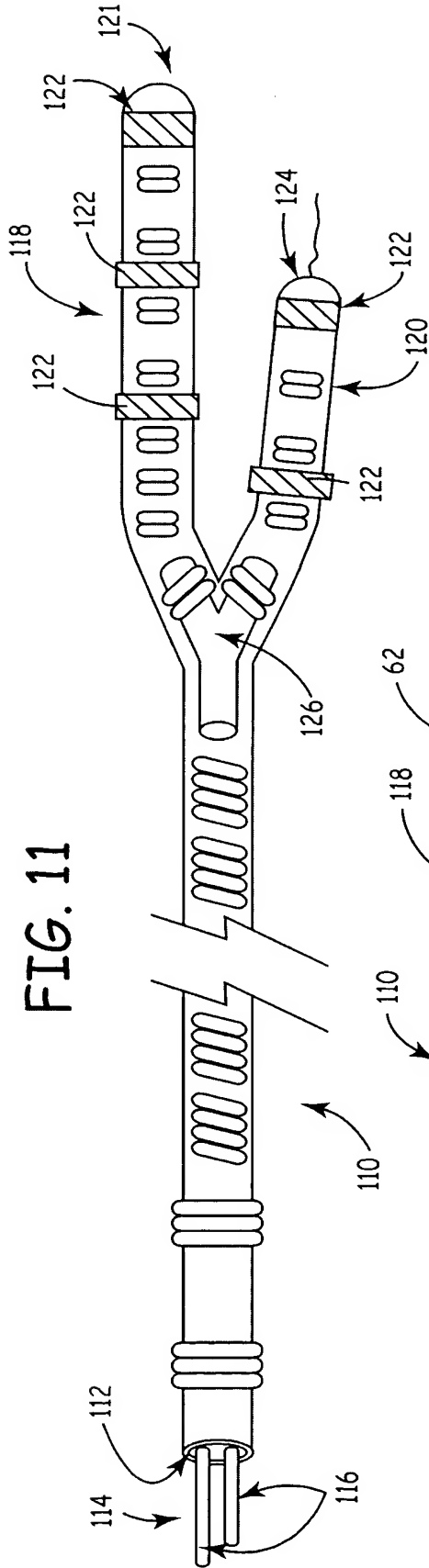

FIG. 12A

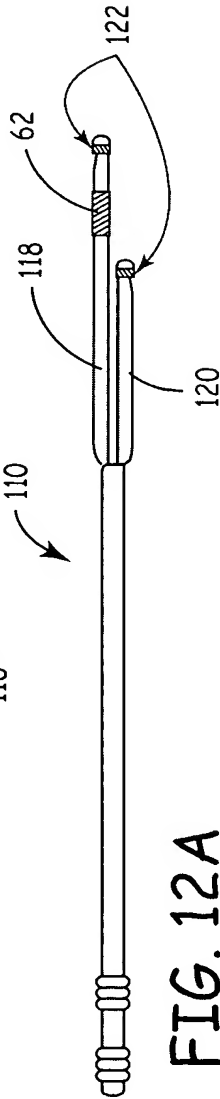

FIG. 12B

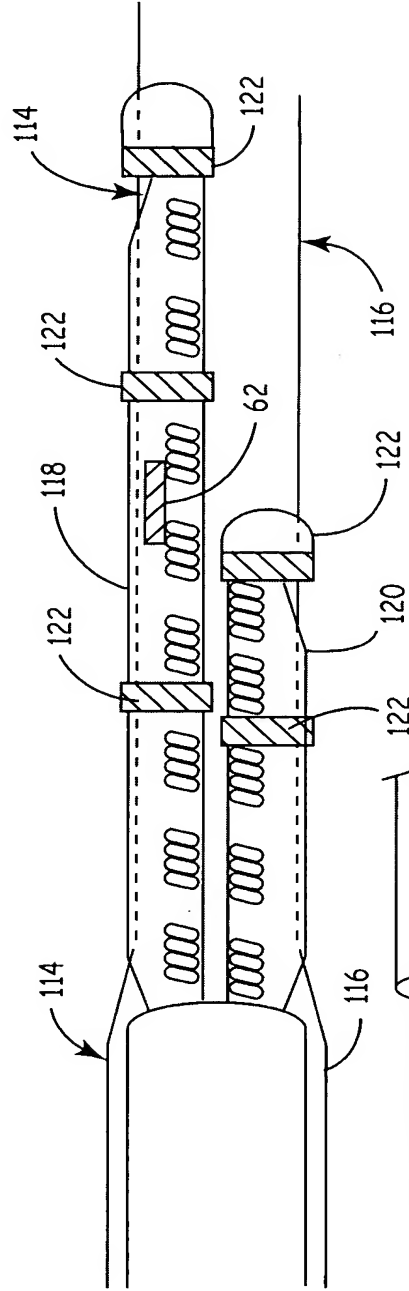

FIG. 12C



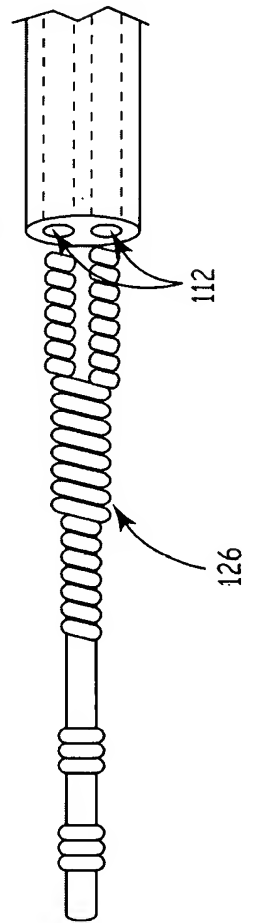

15/17

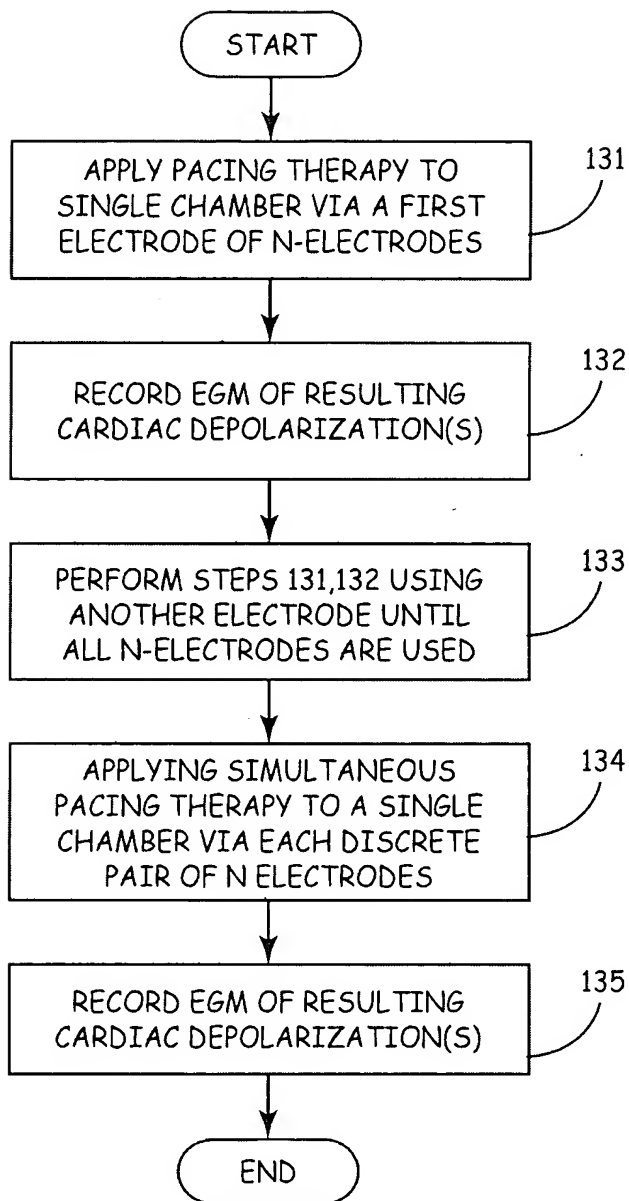

FIG. 13

16/17

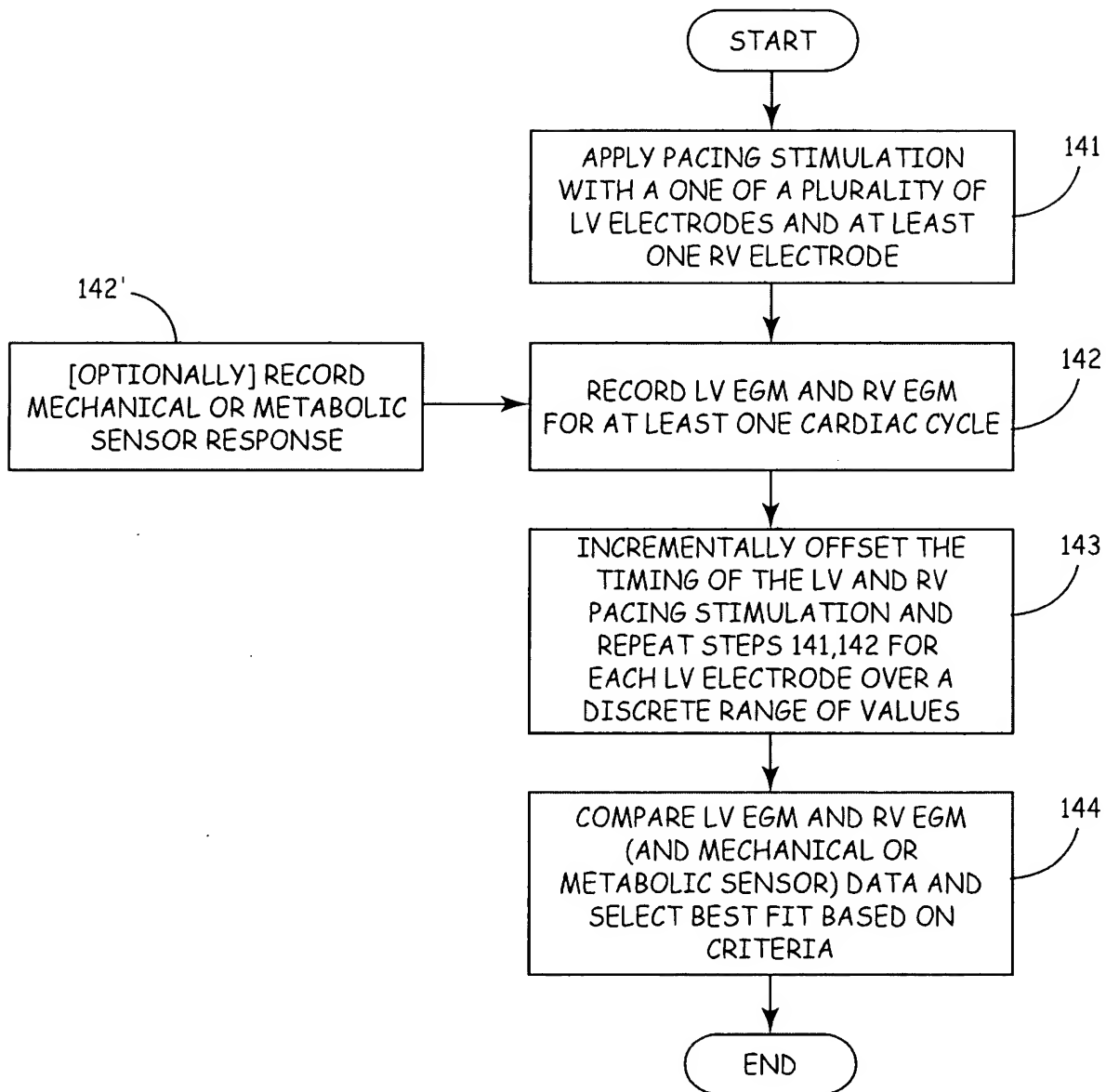

FIG. 14



17/17

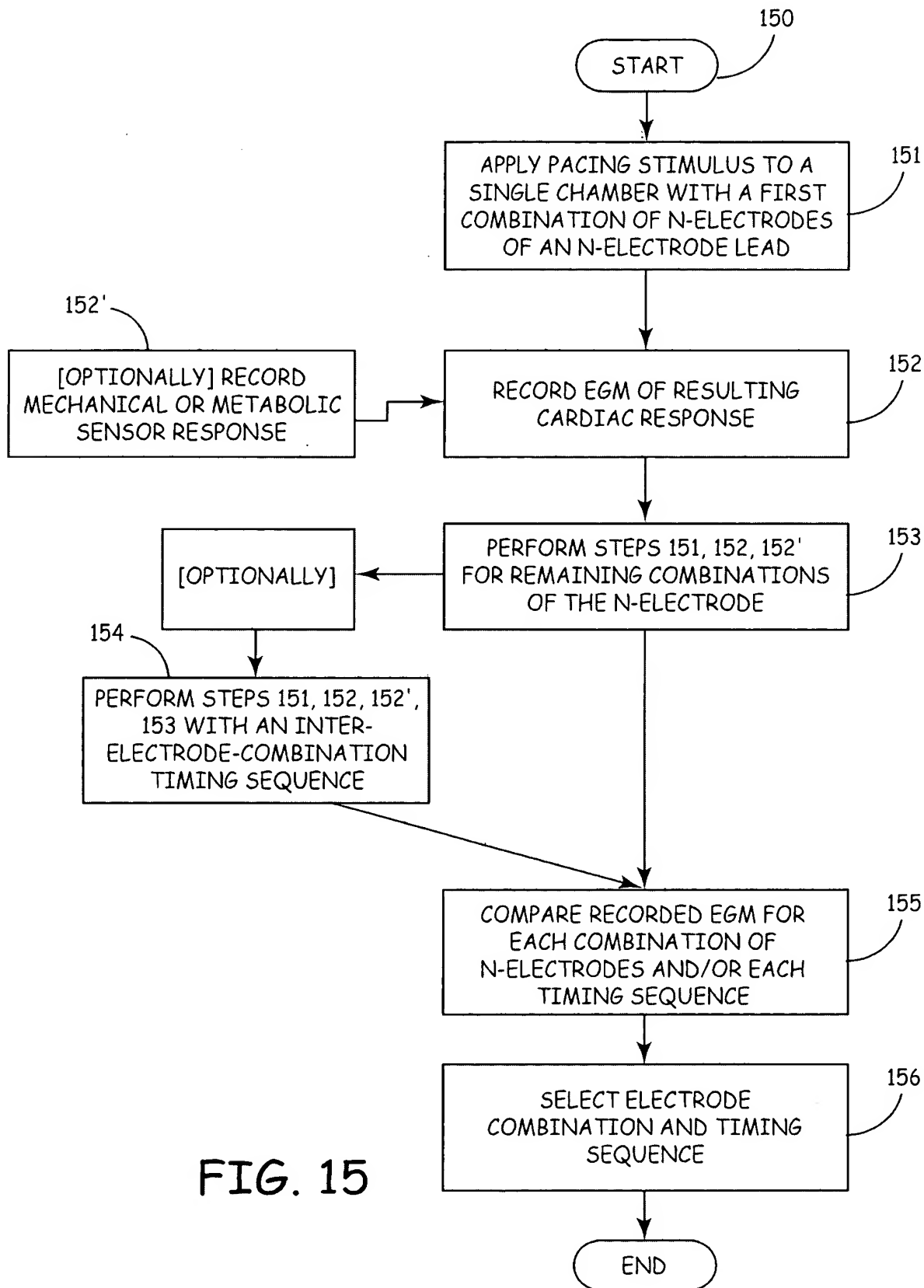

FIG. 15